

Fig 1:

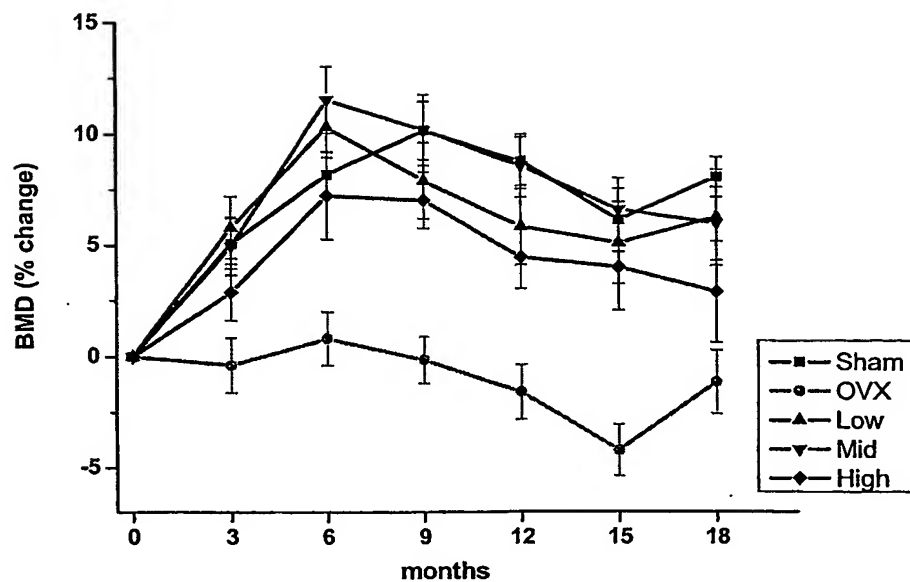

Fig 2:

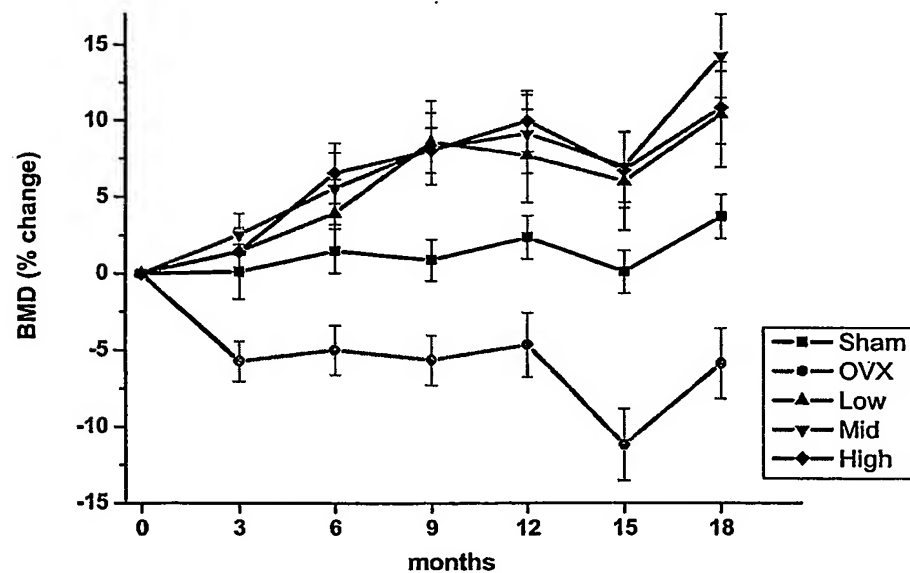

Fig 3:

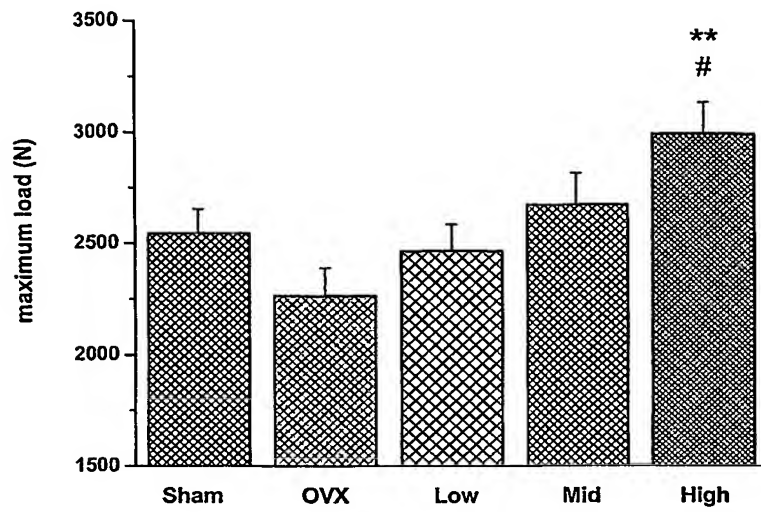

Fig 4:

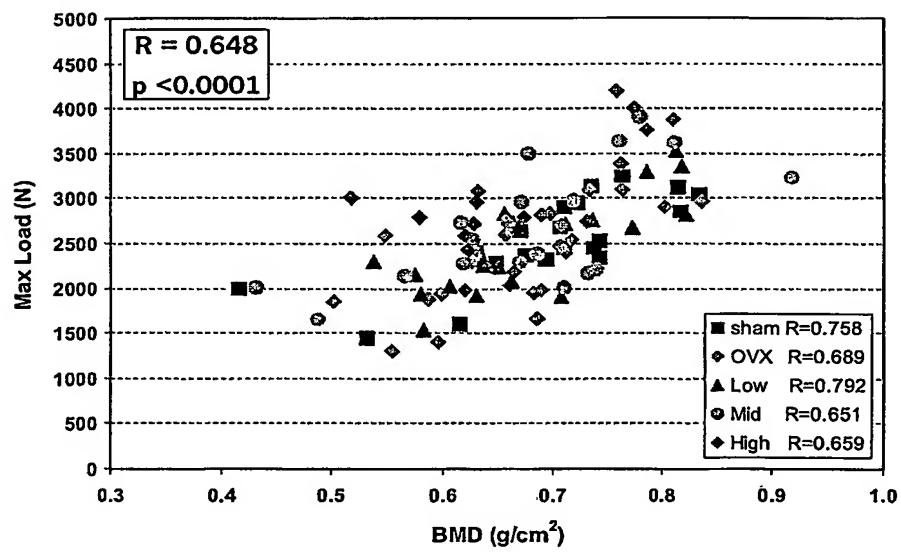

Fig. 15:

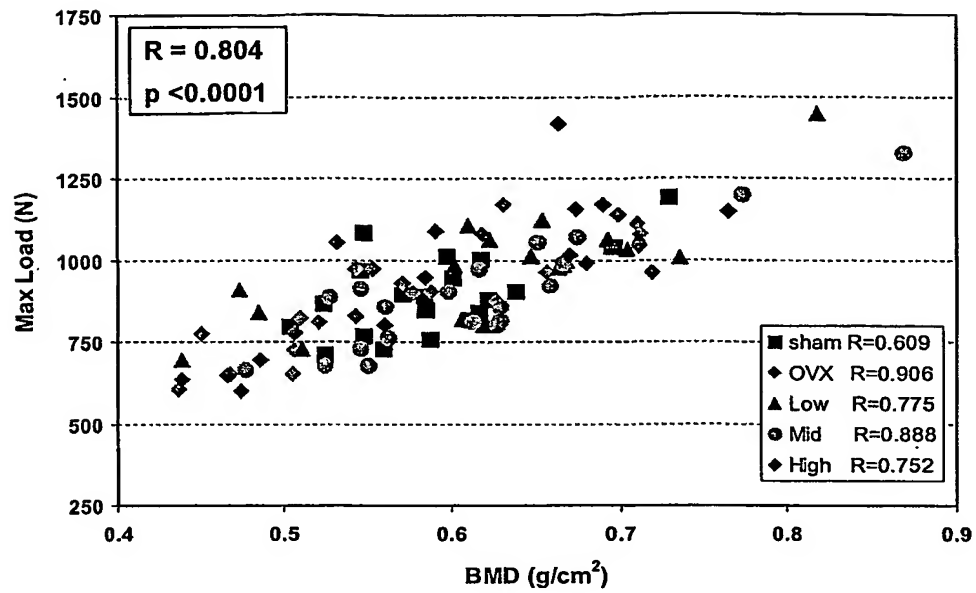

Fig. 6:

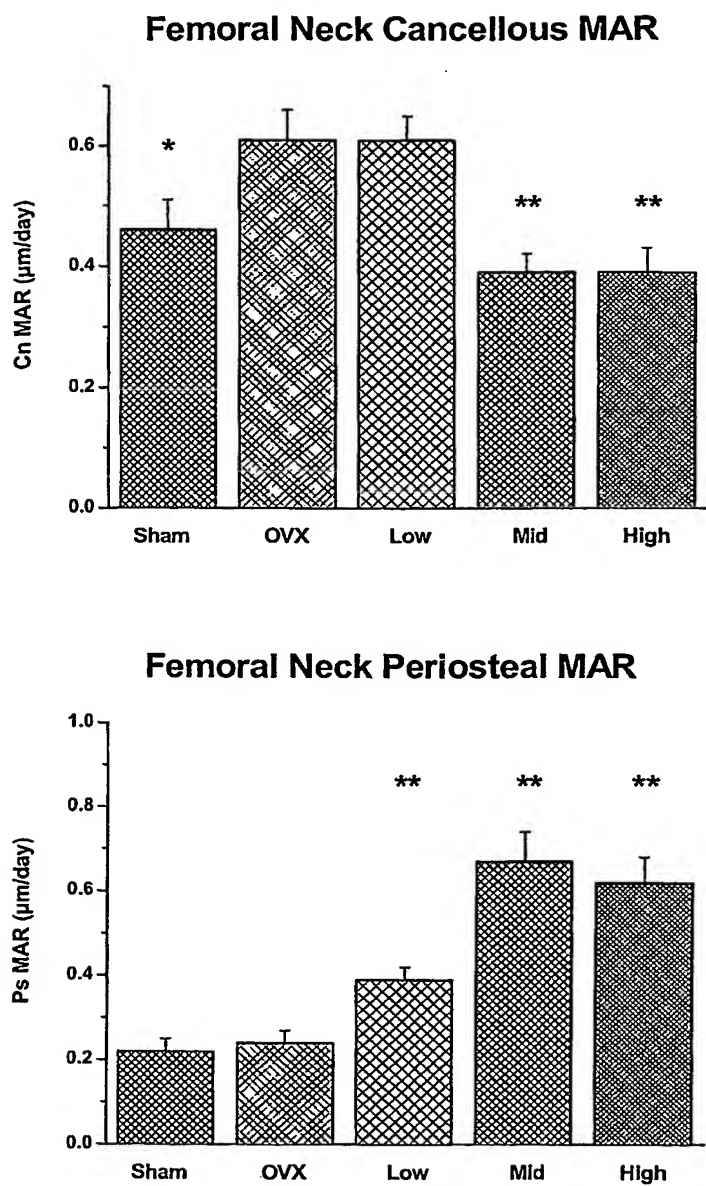

Fig. 7:



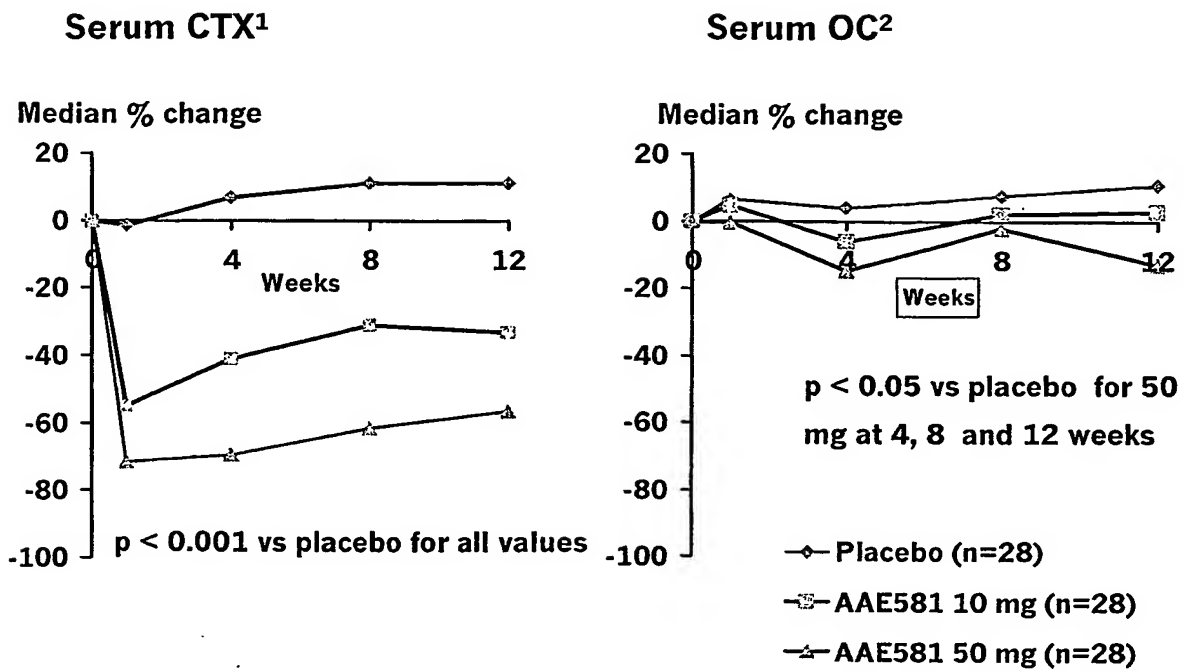

<sup>1</sup> C-terminal telopeptides of type I collagen (Marker for bone resorption)

<sup>2</sup> Osteocalcin (Marker for bone formation)